

Tooth Root Abscess

CASE STUDY – HBOT & VETERINARY MEDICINE

Kahuna



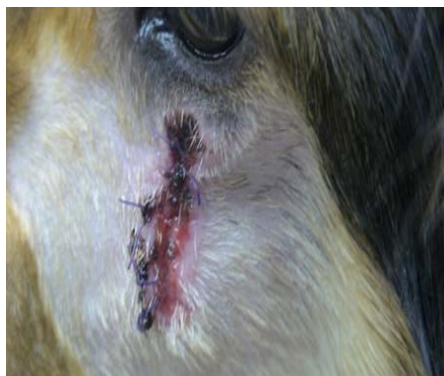

**Pre Hyperbaric
Oxygen Therapy
10/23**



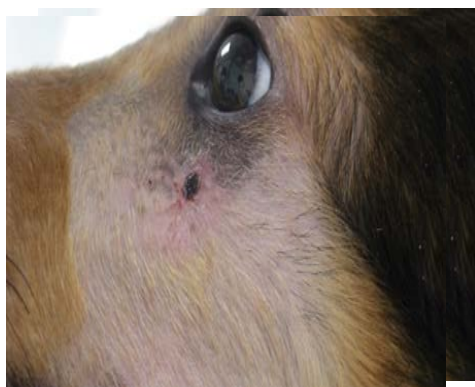

**Post Hyperbaric
Oxygen Therapy
10/26**

Hyperbaric Oxygen Therapy Dates:

- 10/23 - 1 treatment
- 10/24 - 2 treatments
- 10/25 - 2 treatments
- 10/26 - 1 treatment

A middle-aged canine was referred for a non-healing wound just below the left eye. Radiographs revealed a tooth root abscess. Adjunctive HBOT was given along with the antibiotics prescribed by the referring veterinarian. Wound healing occurred rapidly over 4 days. The patient was referred back to the primary care doctor for tooth extraction.